

The lesion in the hand is shown here in close-up.



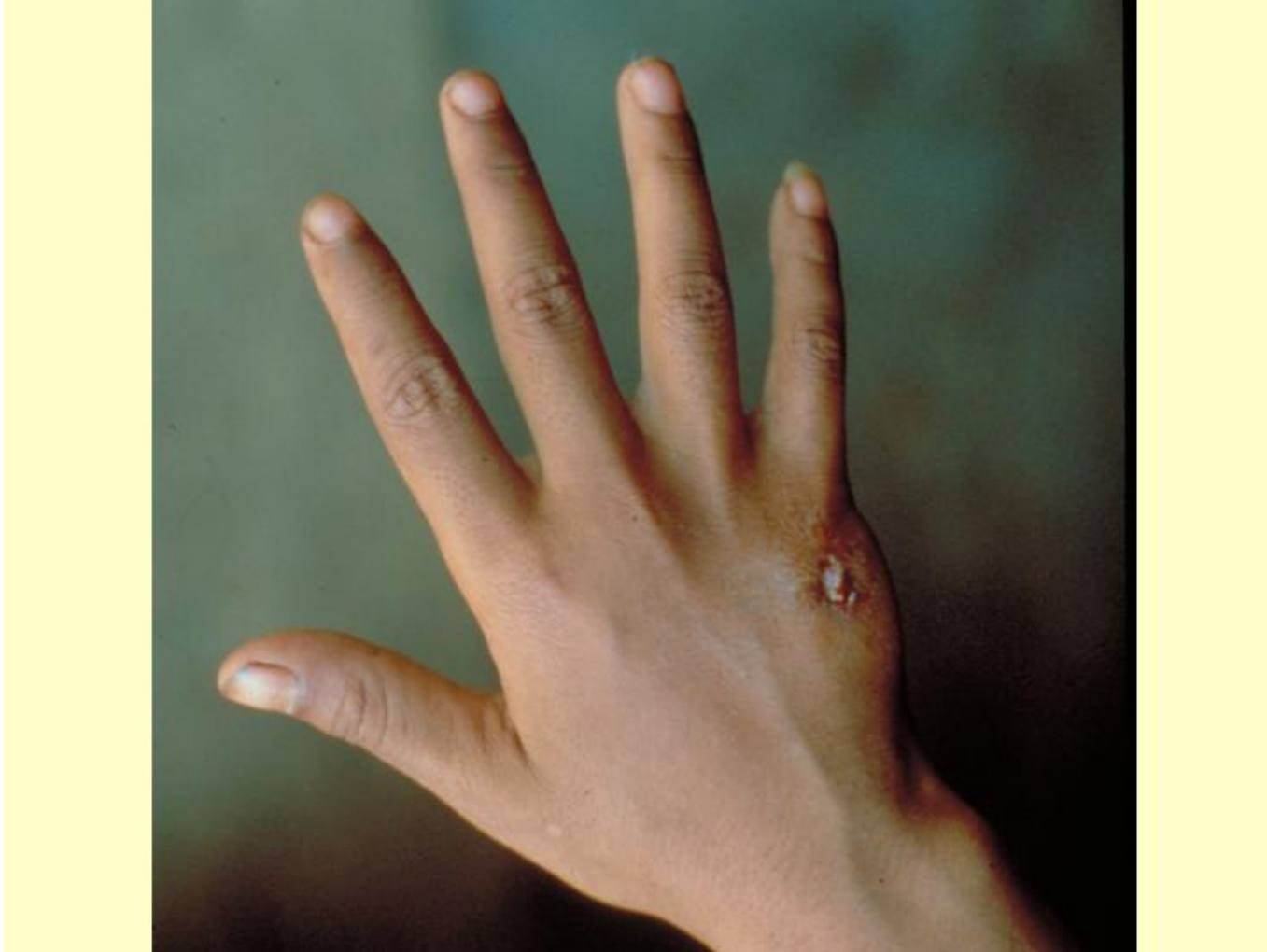

**This girl had an almost completely destroyed hip joint.**



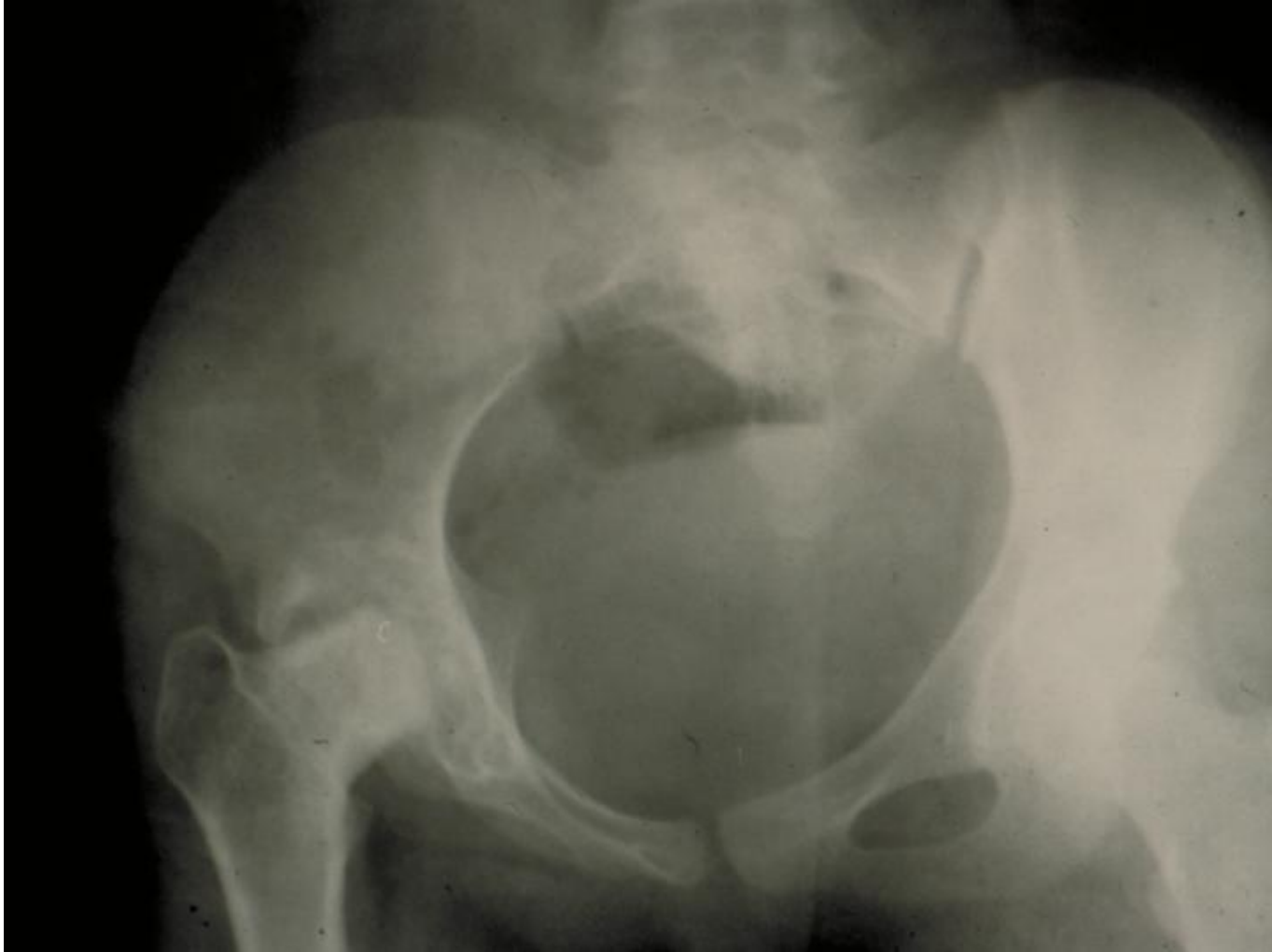

**The diagnosis of tuberculosis of the left hip in this boy was made from the secretion from a sinus draining through the skin by demonstrating acid-fast bacilli.**



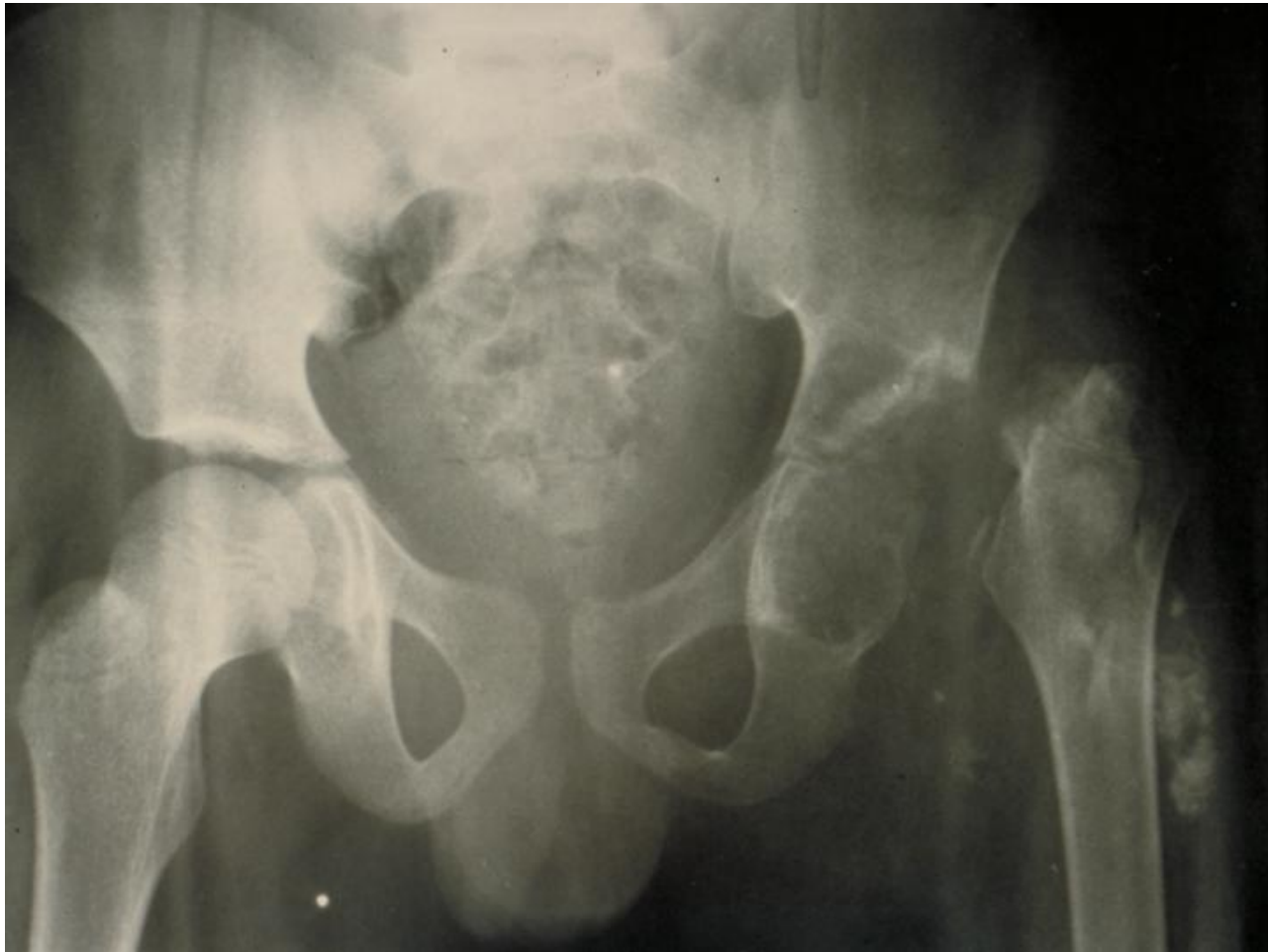

## Tuberculosis of the wrist.



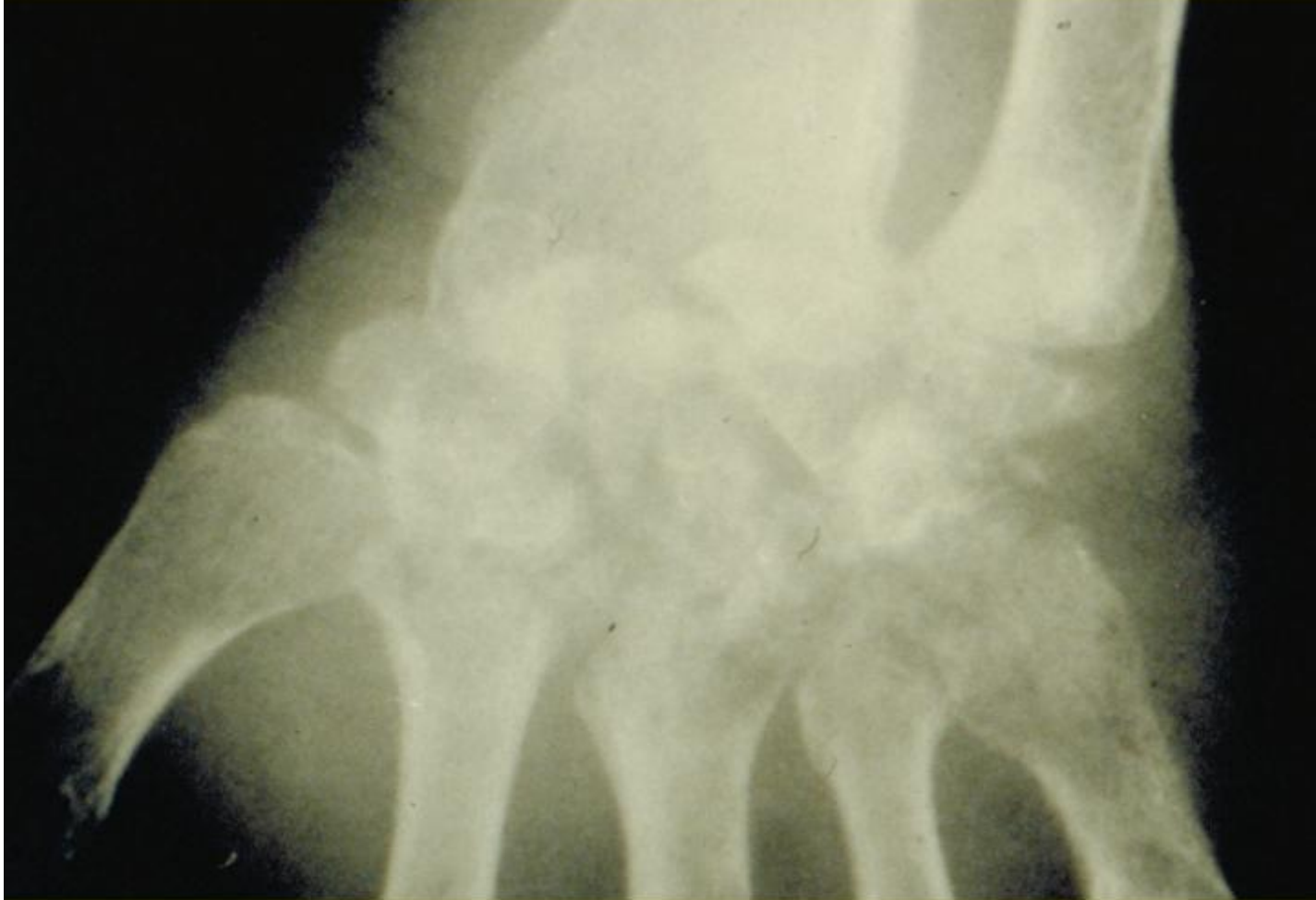

**The radiograph shows the complete destruction of the distal phalanx.**

